Don't judge lymphocytosis by its flow

Noémie Lang and Alexa Samantha Green, Hôpitaux Universitaires de Genève



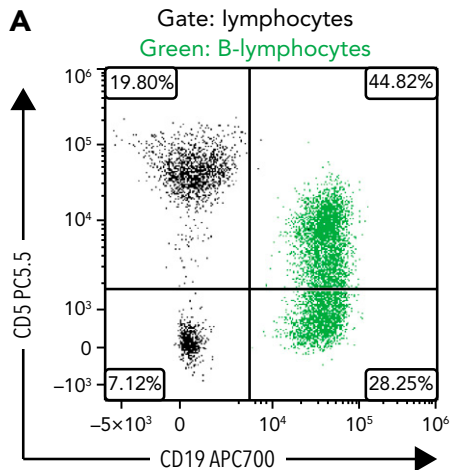

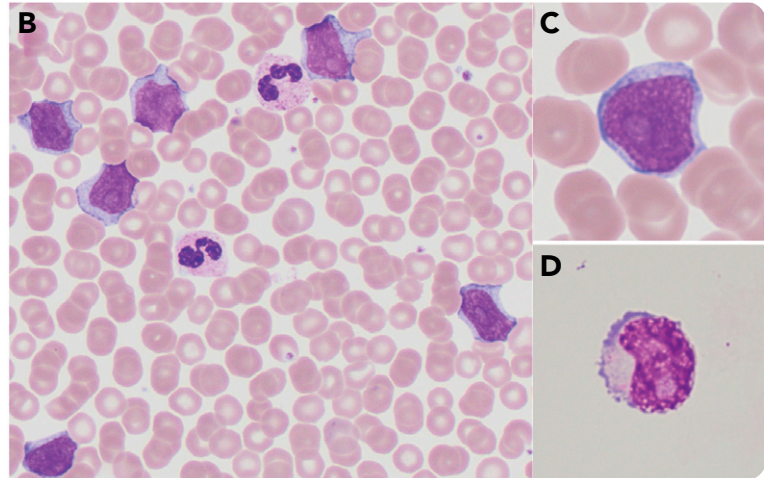

A 76-year-old man who presented with an absence seizure was referred from a local center for further diagnostic examination of an asymptomatic isolated lymphocytosis ($8.5 \times 10^9/L$). Flow cytometry analysis revealed circulating κ -restricted monotypic B cells, positive for CD19/CD5^{partial}/CD79b/FMC7/cytoplasmicBcl2 and negative for CD200/CD23/CD10/CD38/nuclearBcl6 (panel A), suggestive of mantle-cell lymphoma (MCL). However, a blood smear examination revealed cells harboring predominantly round nuclei with prominent nucleoli surrounded by basophilic cytoplasm, highly suggestive of prolymphocytes (May Grunwald Giemsa [MGG]; panel B; original magnification, $\times 50$; panel C; original magnification, $\times 100$). Cytogenetic analysis found an MYC/IGH rearrangement, without CCND1/IGH fusion. Molecular analysis identified IGH somatic hypermutation (SHM) and an IGHV3 clonal rearrangement without TP53 mutation. A fluorodeoxyglucose-positron

emission tomography-computed tomography scan excluded nodal or extranodal infiltration, but examination of cerebrospinal fluid detected the same clone (panel D; MGG, original magnification, $\times 100$). These findings established the diagnosis of B-cell prolymphocytic leukemia (B-PLL) with meningeal involvement.

Twenty to 30% of cases of B-PLL involve expression of CD5. CD200 expression may be negative or weak. The initial immunophenotype suggested MCL. However, in this case, blood smear morphology strongly suggested B-PLL, confirmed by the absence of CCND1 rearrangement, the presence of a MYC translocation, and IGH SHM with a clonal IGHV3. This case highlights the importance of an integrated diagnostic workup in cases of lymphocytosis, including cytology, flow cytometry, cytogenetics, and molecular analyses.